



# Uterine Fibroids

**Amber Bondurant-Sullivan, MD**  
*Assistant Professor, Clinical*  
*Department of Obstetrics and Gynecology*  
*The Ohio State University Wexner Medical Center*

**MedNet21**  
Center for Continuing Medical Education



## Agenda

- ▶ Background
- ▶ Epidemiology
- ▶ Etiology
- ▶ Types of Uterine Fibroids
- ▶ Natural History
- ▶ Risk Factors
- ▶ Symptoms
- ▶ Diagnosis
- ▶ Impacts on quality of life, fertility, pregnancy
- ▶ Treatment options

## Case Presentation

- ▶ MB is a 33 yo AA woman who presents to your office with complaints of increasing fatigue. Her only significant past medical history is Class 1 obesity. While obtaining her history she reveals that she has a long history of very heavy menstrual cycles. She states that she has to wear multiple pads at one time and changes them frequently during her menses. She often passes large clots and soils her clothing. She also states that she misses work often during her menstrual cycle due to severe cramping. Her cycles occur every 28 days and last for 5-6 days. She feels like her bleeding has increased in the last year. She does not use any contraception and is not sexually active. She does state she feels increasing bladder pressure. She says her mother and sister both had hysterectomies for uterine fibroids.

## Case Presentation Cont.

- ▶ PMH: Class 1 obesity
- ▶ PSH: none
- ▶ Social: Negative
- ▶ FH: HTN in mother.
- ▶ Vitals: normal
- ▶ Physical exam:
  - ▶ General: Well appearing
  - ▶ CV: RRR
  - ▶ Resp: CTAB
  - ▶ Abd: obese, nontender throughout. Palpable mass at the umbilicus.
  - ▶ Pelvic: Enlarged uterus up to the umbilicus
- ▶ Labs
  - ▶ TSH: normal
  - ▶ CBC: Hgb 8.9, MCV 65, Plts 200

## Background: Uterine Fibroids

- ▶ Leiomyoma, Fibroids, Fibroid tumors, Myomas
- ▶ Definition = Benign solid neoplasms composed to smooth muscle and fibroblasts
- ▶ Vary in size and location within the uterus
- ▶ Most common solid and symptomatic neoplasm in women
- ▶ Leading indication for hysterectomy



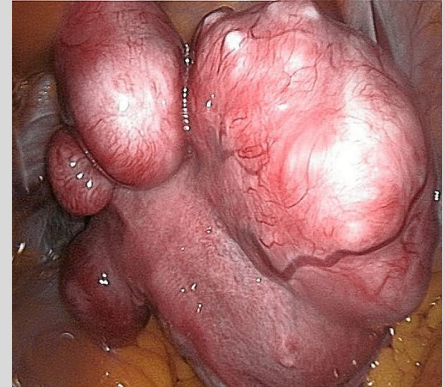

By Hic et nunc - Own work, CC BY-SA3.0, <https://commons.wikimedia.org/w/index.php?curid=7075838>

## Epidemiology

- ▶ Estimated to occur in up to **70%** of women by menopause. The true incidence difficult to determine because most cases are asymptomatic and go undiagnosed
- ▶ Approximately 25% become clinically significant enough to require any intervention.
- ▶ Prevalence increases until menopause, then declines
- ▶ Black women have a 2-3x higher incidence at all age groups as compared to all other women
  - ▶ Black women are typically diagnosed at earlier ages, are more likely to be anemic, develop clinically significant symptoms earlier, and have larger uteri at the time of diagnosis.

# Etiology

- ▶ The exact cause is unknown
- ▶ Advances have been made in understanding the molecular biology of fibroids and their dependence on genetic, hormonal and growth factors
  - ▶ **Genetic** - more than 100 genes and genetic abnormalities have been studied and may have implications in leiomyoma development. Research is ongoing.
  - ▶ **Hormones** - Both increase in number and responsiveness of receptors for estrogen and progesterone appear to promote fibroid growth
    - ▶ Found more in hyper estrogenic states such as obesity, HRT use menopausal women, early menarche or late menopause, anovulatory states, etc.
    - ▶ Growth decreases after menopause and with medications that cause a menopausal state
  - ▶ **Growth Factors**
    - ▶ Growth factors produced locally by smooth muscle cells and fibroblast appear to promote fibroid growth

# Types of Uterine Fibroids

- ▶ A standardized leiomyoma sub-classification system was developed by the International Federation of Gynecology and Obstetrics (FIGO) to describe fibroid location in relation to the endometrial and serosal surfaces of the uterus.
  - **Submucosal** – project into the cavity of the uterus
  - **Intramural** – Growth within the myometrium or muscle of the uterus
  - **Subserosal** – Growth on the outermost serosal layer of the uterus (outside of the muscle)
  - **Pedunculated** – Hang off of a stalk (outside or inside the uterus)



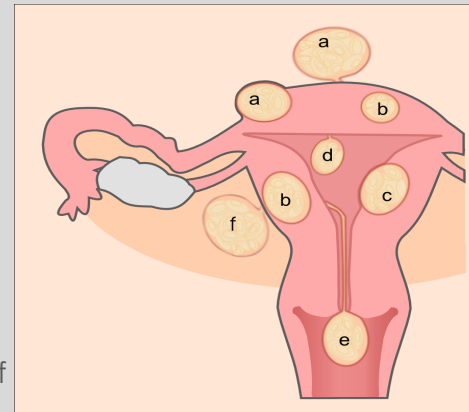

Schematic drawing of various types of uterine fibroids: a=subserosal fibroids, b=intramural fibroids, c=submucosal fibroid, d=pedunculated submucosal fibroid, e=cervical fibroid, f=fibroid of the broad ligament

By Hic et nunc - Own work, CC BY-SA 3.0, <https://commons.wikimedia.org/w/index.php?curid=18257167>

# Natural History of Fibroids

- ▶ Most grow slowly – 9% growth rate over 12 months
- ▶ Growth rate decreases after age 35 years in white women, but not in black women
- ▶ Most reduce in size with the onset of menopause
- ▶ Rapid growth in premenopausal women generally does not indicate sarcomatous change
- ▶ Fibroids become calcified or degenerate in menopausal women

# Risk Factors

- ▶ Both modifiable and non-modifiable risk factors have been associated with leiomyoma development
- ▶ These include
  - ▶ **Age**
  - ▶ **Race**
  - ▶ **Family History** – 1<sup>st</sup> degree relatives with fibroids confer 3.5x increased risk
  - ▶ **Endogenous/Exogenous hormonal factors**
  - ▶ **Obesity** – High BMI is associated with a modest increase risk of fibroids by way of increasing endogenous estrogen production.
  - ▶ **Parity** – several studies suggest a protective effect of pregnancy on development of fibroid with 3 or more deliveries decreasing risk up to 5-fold

## Risk Factors

- ▶ Lifestyle factors - Have been demonstrated to potentially modify signaling pathways and molecular mechanisms involved in fibroid development and growth
  - ▶ **Diet** – diet rich in red meat, ham, beef increase risk of fibroids
  - ▶ **Exercise** – woman who exercise regularly are at lower risk than those who do not exercise
  - ▶ **Caffeine Use** – increased use at earlier age increases risk
  - ▶ **Smoking** – variable data on if this increases or decreases risk. Research ongoing
  - ▶ **Alcohol Consumption**
  - ▶ **Stress**

## Symptoms

- ▶ Abnormal Uterine Bleeding (most common presenting symptom)
  - ▶ Heavy or prolonged menstrual cycles
  - ▶ With or without associated anemia
- ▶ Increased pelvic cramping or pain
- ▶ Sequelae of uterine enlargement (Bulk Symptoms)
  - ▶ Pelvic Pressure
  - ▶ Urinary frequency or pressure
  - ▶ Constipation or change in bowel habits
- ▶ Abdominal distension
- ▶ Infertility\*

# Diagnosis

- ▶ Complete medical history
- ▶ Physical Exam → Abdominal and Pelvic Exam
  - ▶ Incidentally found or in exam for a woman with symptoms
  - ▶ Not all fibroids can be palpated
  - ▶ Generally a uterus that is enlarged to the size of 12 or 14 week pregnancy is readily palpated on exam



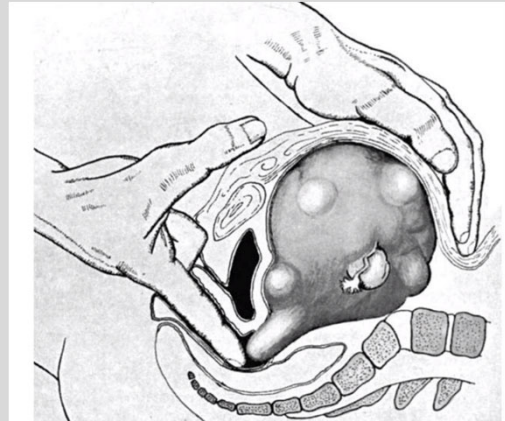

# Diagnosis

## ▶ Imaging

- ▶ Transvaginal ultrasound
  - ▶ is a useful screening test to assess for leiomyoma and should be your initial imaging modality of choice
  - ▶ Provides good assessment of size and number of fibroids
- ▶ Submucosal fibroids (intracavitary)
  - ▶ Saline Sonography
  - ▶ Hysterosalpingogram
  - ▶ Hysteroscopy



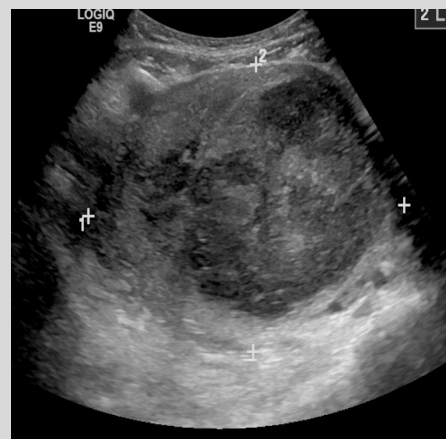

By James Heilman, MD - Own work, CC BY-SA 3.0, <https://commons.wikimedia.org/w/index.php?curid=15376336>



# Diagnosis

## ▶ Imaging

- ▶ Pelvic MRI
  - ▶ Useful for surgical planning
  - ▶ allows evaluation of number, size location and proximity to bladder, rectum, tubal opening in uterine cavity and endometrium
  - ▶ Not generally required
- ▶ CT scan
  - ▶ Generally less useful in the evaluation of fibroids

- ▶ Diagnostic evaluation should exclude other causes of AUB and pelvic masses based on history and physical exam findings



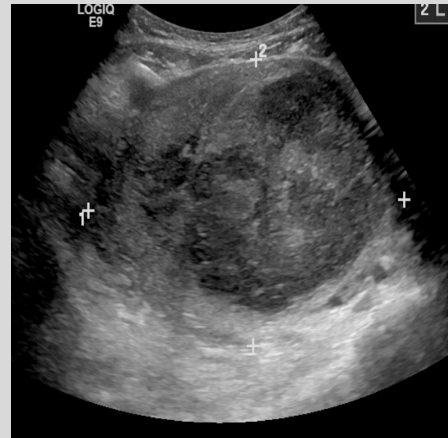

By James Heilman, MD - Own work, CC BY-SA 3.0, <https://commons.wikimedia.org/w/index.php?curid=15376336>

# Impacts on Fertility, Pregnancy, and quality of life



# Fibroids and Fertility

- ▶ True cause of infertility in only 1-3% infertile patients
- ▶ Many women experiencing infertility or recurrent miscarriage are found to have fibroids  
→ May not be related to their infertility
- ▶ All other causes of infertility should be ruled out before fibroids implicated as the cause
- ▶ Procedural removal of fibroids => Myomectomy
  - ▶ Data inconclusive as to if this increases fertility
  - ▶ Depends on location of the fibroids
    - ▶ **Submucosal** – Data suggest that removal can improve fertility outcomes
    - ▶ **Subserosal** –Have not been shown to be implicated in fertility
    - ▶ **Intramural** – Located in the muscle of the uterus. Can decrease fertility depending on size and location. Removal has not been shown to IMPROVE fertility
- ▶ **Take Away - Until fibroids proven to be the cause of infertility, removal may not improve fertility.**

# Fibroids and Pregnancy

- ▶ Found in 18% of first trimester ultrasounds
- ▶ Often have NO impact on pregnancy
- ▶ Most do not increase in size during pregnancy, but they can due to hormonal stimulation
  - ▶ Can Degenerate (necrosis in center) in pregnancy → intense pain, fever
- ▶ Fibroids can affect pregnancy by increasing rates of
  - ▶ Fetal growth restriction
  - ▶ Malpresentation
  - ▶ Early Labor
  - ▶ Prolonged or dysfunctional labor
  - ▶ Hemorrhage after delivery
  - ▶ Early pregnancy loss (miscarriage)

# Quality of Life Issues



- ▶ Heavy bleeding and pain and impact all aspects of life
  - ▶ Anemia
  - ▶ Hospitalizations
  - ▶ Impaired work productivity
  - ▶ Embarrassment
  - ▶ Increased cost of pads/tampons
  - ▶ Emotional distress
  - ▶ Avoidance of social engagement
  - ▶ Financial burdens

# Treatment options



## Treatment options - overview



- ▶ Variety of options available which include
  - ▶ **Expectant Management** → watchful waiting
  - ▶ **Medical therapies**
    - ▶ Hormonal therapies
    - ▶ Non-Hormonal medical therapies
  - ▶ **Surgical treatments**
    - ▶ Myomectomy
    - ▶ Hysterectomy
  - ▶ **Interventional Therapies**
    - ▶ Radiologic procedures
- ▶ Alternative therapies
  - ▶ Complementary and alternative therapies such as acupuncture, herbal preparations, alternative medicines lack data in effectiveness

## Expectant Management



- ▶ Appropriate in women who have no or minimal symptoms or do not desire therapy
- ▶ Rarely results in harm. Fibroids do not become cancerous and data has not shown clinical meaningful change in symptoms with short term follow up of 1 year.
- ▶ In asymptomatic patients or those who do not desire intervention, it is appropriate to consider expectant management as a long term management plan.
- ▶ Can monitor based on symptoms or changes in physical exam

# Medical Therapies

- Generally treat bleeding symptoms as they do not decrease the size of fibroids
- There is insufficient comparative evidence currently to guide recommendations on first-line medical therapies, thus decision on medical therapy should be individualized

## Hormonal

- ▶ Contraceptive pills
- ▶ Progesterone pills
- ▶ Depot Provera
- ▶ Levonorgestrel Intrauterine Devices
  - ▶ Expulsion rates are higher (11% vs 0-3%) in women with leiomyoma, particularly those with submucosal fibroids.

## Non-Hormonal

- ▶ NSAIDs → not shown to improve bleeding related to fibroids
- ▶ Gonadotropin – Releasing Hormone Antagonist
  - ▶ Reversible suppression of gonadotropins and ovarian sex hormones → temporary menopausal state
  - ▶ Can be used up to 2 years with add back therapy → reduce impacts of hypoestrogenic state
  - ▶ Can Decrease size temporarily
  - ▶ Generally used as bridge to surgery or interventional procedure
- ▶ Tranexamic Acid
  - ▶ Antifibrinolytic medication that prevents fibrin degradation → slows heavy bleeding

# Surgical Therapies - Myomectomy

Procedural intervention and surgical approaches treat bulk symptoms and bleeding by decreasing fibroid mass

- ▶ Myomectomy
  - ▶ Removal of the fibroids from the uterus
  - ▶ Uterus remains intact
  - ▶ Types
    - ▶ Hysteroscopic
    - ▶ Laparoscopic
    - ▶ Abdominal
- ▶ Advantages
  - ▶ Retains uterus for future fertility or personal preference
  - ▶ Will improve bleeding and pressure symptoms
  - ▶ Depending on location can improve fertility
- ▶ Disadvantages
  - ▶ Fibroids may grow back
  - ▶ Increased blood loss during procedure and general surgical risks
  - ▶ Creation of adhesions/scar tissue
  - ▶ May require cesarean section if becomes pregnant
  - ▶ Increased rates of re-intervention in younger women

# Hysterectomy

- ▶ Complete removal of the uterus and fibroids
- ▶ For women who have completed child bearing
- ▶ Types
  - ▶ Abdominal
  - ▶ Laparoscopic
  - ▶ Vaginal
  - ▶ Total – removal of uterus and cervix
  - ▶ Supracervical – removal of uterus and leave cervix
- ▶ Advantages
  - ▶ True definitive management of fibroids and symptoms
- ▶ Disadvantages
  - ▶ Depending on approach can have a longer hospitalization.
  - ▶ Longer recover 4-6 weeks
  - ▶ Surgical risks
  - ▶ Loss of fertility

# Interventional Therapies

- ▶ Radiologic procedures that reduce size of fibroids and bleeding
- ▶ Recommended for women who wish to maintain their uterus
- ▶ Procedures
  - ▶ Uterine Artery Embolization
  - ▶ Radiofrequency ablation
  - ▶ Focused ultrasound

# Deciding on the treatment

- ▶ Decision should be individualized based
  - ▶ Patient preferences
  - ▶ Symptoms severity
  - ▶ Patient short and long term goals
- ▶ Providers should discuss ALL options and have a in depth discussion on recommendations for therapy based on the individuals needs

# References

- ▶ Management of of Symptomatic Uterine Leiomyomas. American College of Obestetrics and Gynecology Practice Bulletin. Number 228. Vol 137, No. 6, June 2021
- ▶ Al-Hendy A, Myers ER, Sterward E. Uterine Fibroids: Burden and Unmet Medical Need. Semin Reprod Medicin 2017; 35: 473-480
- ▶ Pavone D, Clemenza S, Sorbi F, Fambrini M, Petraglia F. Epidemiology and Risk Factors of Uterine Fibroids. Best Practice and Research Clinical Obstetrics and Gynecology 2018; 46: 3-11
- ▶ Whynott R, Vaught KC, Segars JH. The effect of Uterine Fibroids on Infertility: A Systematic Review. Semin Repod Med; 2017: 35: 523-532
- ▶ Borah B et al. The Impact of Uterine Leiomyomas: A National Survey of Affected Women NIH. Am J Obstet Gynecol. 2013 October ;



# Uterine Artery Embolization for Symptomatic Leiomyomas: Who, Why, How

**Mamdouh Khayat, MD**

*Assistant Professor - Clinical*

*Division of Vascular & Interventional Radiology*

*Department of Radiology*

*The Ohio State University Wexner Medical Center*

**MedNet21**  
Center for Continuing Medical Education



## Disclosures

*No conflicts of interest.*



# Objectives

1. Patient evaluation: Initial work-up and how to optimize patient selection for uterine artery embolization (UAE)
2. Uterine arterial anatomy: Learn to identify and work around arterial anomalies
3. UAE technical aspects: Learn the proper tools for technical success
4. Synergistic analgesia and managing postprocedural pain
5. Postprocedure Care: How to manage patients post-embolization
6. Outcomes: Defining technical and clinical success and expected patient outcomes
7. Comparison of treatment modalities: Exploring the objective data





*Focused History*

- Characterize abnormal bleeding
- Evaluate for bulk symptoms
- Pelvic pain
- Symptomatic anemia
- Pre- or Postmenopausal?
- Fertility



## *Physical Exam*

- An enlarged, mobile uterus (***correlating to a weight of approximately 300 g or 12 weeks of pregnancy***) with irregular contour is consistent with fibroids
- Recent gynecologic examination by an OB/GYN



## *Laboratory Studies*

- CBC
- Basic chemistry panel
- PT/INR
- Pregnancy test prior to intervention
- Documentation of recent Pap smear and endometrial biopsy in instances of abnormal uterine bleeding



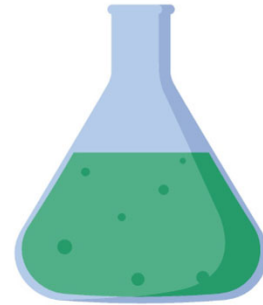

*Imaging*

- **Ultrasound is the gold standard:** 90% to 99% sensitivity, but it may not detect subserosal or diminutive fibroids
  - Advent of 3D imaging technology can improve spatial resolution with coronal reconstruction of uterus
- Ultrasonography after infusion of saline into the uterine cavity can delineate submucosal myomas and indicate the proximity of intramural myomas to the endometrial cavity
- **MRI** provides *highest* spatial resolution and more information on number of fibroids, size, vascularization, relationship with the endometrial cavity and serosal surface, and boundaries with normal myometrium
  - May help exclude other uterine pathology, particularly adenomyosis
  - Suboptimal in excluding malignancy



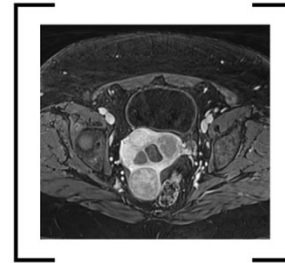

Lumsden MA, Hamoodi I, Gupta J, Hickey M. Fibroids: diagnosis and management. *BMJ*. 2015;351:h4887.  
 Andreotti RF, Fleischer AC. Practical applications of 3D sonography in gynecologic imaging. *Radiol Clin North Am*. 2014;52:1201-1213.

### Goals of therapy...

*Improve quality of life,  
 decrease menstrual  
 bleeding, and reduce  
 bulk symptoms and  
 pelvic pain*

- Embolization of uterine arteries has been used for many years to control serious postpartum bleeding
- First published case in which it was recognized that uterine artery embolization (UAE) could have a therapeutic effect on symptomatic leiomyomata was in 1995 by Ravina *et al.*
- **Rationale: Superselection and embolization of the uterine arteries leads to ischemic necrosis**

Ravina J, Herbretreau D, Girau-Vigneron N, Bosiret JM, Houdart E, Aymard A, et al. Arterial embolization to treat uterine myomata. Lancet 1995;346:1671-2.





## Patient Selection



- **Inclusion criteria:** patients with symptomatic leiomyomatous uterus confirmed by imaging and low-probability of malignant etiology
  - *May consider endometrial biopsy for all postmenopausal women with vaginal bleeding, for all women with irregular vaginal bleeding, and for all women over 40 years of age with regular menorrhagia.*
- **Exclusion criteria:** malignancy, tortuosity and advanced atherosclerosis of iliac or uterine arteries or both on pre-procedural imaging, active salpingitis or endometritis, and unregulated coagulation parameters

Vidantham et al. Uterine Fibroid Embolization: Preprocedure Assessment Techniques in Vascular and Interventional Radiology, Vol. 5, No. 1 (March), 2002, pp 2-16

## Pre-Intervention Imaging

### Ultrasound

- Gold standard
- Highly sensitive: 90% to 99% sensitivity, though suboptimal for subserosal or diminutive fibroids
- In patients with extremely large uteri, ultrasound may not be capable of visualizing the entire uterus
- Ultrasonography after infusion of saline into the uterine cavity can delineate submucosal myomas and indicate the proximity of intramural myomas to the endometrial cavity

### MRI

- MRI provides highest spatial resolution and more information on number of fibroids, size, vascularization, relationship with the endometrial cavity and serosal surface, and boundaries with normal myometrium
- May help exclude other uterine pathology, particularly adenomyosis
- Suboptimal in excluding malignancy

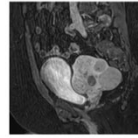

### CT

- Useful to identify the characteristics of the main artery supplying the uterus and any arterial atherosclerosis or obstruction that could contraindicate catheter-directed therapy

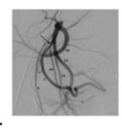
## Vascular Anatomy

- Internal iliac artery (IIA) bifurcates into anterior and posterior division
- Generally, the posterior division gives rise to the superior gluteal, iliolumbar and lateral sacral arteries
- Uterine artery is typically the **first branch of the anterior division of the internal iliac artery**, arising anteromedially







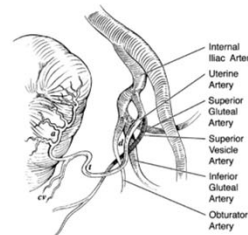

## Anatomical Variability




- Gomez-Jorge et al have described 5 distinct anatomic patterns
- The two most common are the classic pattern, and the other is a trifurcation of the IIA, wherein the UA originates at the same point as the anterior and posterior IIA divisions.




**Type I-** Uterine Artery is the first branch of the Inferior Gluteal Artery



**Type II-** Uterine Artery is the second or third branch of the Inferior Gluteal Artery



**Type III-** Internal Iliac Artery trifurcates into the Uterine, Superior & Inferior Gluteal Artery



**Type IIIa-** Internal Iliac Artery bifurcates into the Uterine Artery & Superior Gluteal Artery, with Inferior Gluteal Artery arising from the Superior Gluteal Artery




**Type IV-** Uterine Artery arises from the Internal Iliac Artery above its bifurcation

Gomez-Jorge J, Koojung A, Spies J. Uterine artery anatomy relevant to uterine brachyponaxia embolization. SCVIR UAE Conference, Washington, DC, 2000.


ez-Jorge et al have described 5 distinct anatomic patterns. The two most common are the classic pattern, and the other is a trifurcation of the IIA, wherein the UA originates at the same point as the anterior and posterior IIA divisions.




**Type I-** Uterine Artery is the first branch of the Inferior Gluteal Artery



**Type II-** Uterine Artery is the second or third branch of the Inferior Gluteal Artery



**Type III-** Internal Iliac Artery trifurcates into the Uterine, Superior & Inferior Gluteal Artery



**Type IIIa-** Internal Iliac Artery bifurcates into the Uterine Artery & Superior Gluteal Artery, with Inferior Gluteal Artery arising from the Superior Gluteal Artery



**Type IV-** Uterine Artery arises from the Internal Iliac Artery above its bifurcation

- UA diameter can vary greatly, from as small as 1 to 2 mm to as large as 5 or 6 mm.
- The intrauterine branches of both UAs freely anastomose within the body of the uterus, with excellent cross-filling between the 2 circulations
- Treatment with GnRH agonists such as leuprolide (Lupron) tend to make the UAs smaller and more spastic.

Worthington-Kirsch et al. Uterine Fibroid Embolization: Technical Aspects. Techniques in Vascular and Interventional Radiology, Vol 5, No 1 (March), 2002: pp 17-34



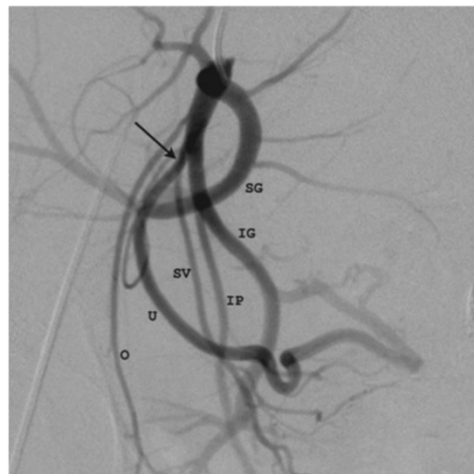

## UAE Preparation

- Peri-procedural medications:
  - Antibiotics: 2 g of cefazolin (*Ancef*)
  - Anti-inflammatory: *Toradol* 30 mg given pre- and postembolization to reduce inflammation caused by embolization
- Anesthesia: Moderate or GA
- Access: Unilateral femoral or *radial*
- Foley balloon is introduced into the bladder to help with intra-procedural orientation and to optimize visualization




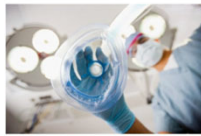

## Why Trans-Radial?

- Decreased access site complications
  - More superficial than femoral with no adjacent critical structures
  - Easy compressibility for hemostasis
- Patient comfort
  - Early ambulation, strong patient preference, improved quality-of-life metrics
- Reduced Cost
  - Faster discharge, decreased use of closure devices





## Catheterization



- Initial pelvic angiography is performed to evaluate iliac vessels
- Selective DSA of the internal iliac artery is performed with a 5-French vertebral or cobra catheter
- Ideally 25°–55° ipsilateral oblique view to identify the UA and identify nontarget branches
- Superselective microcatheter catheterization of the uterine artery is performed using the same ipsilateral oblique
- Ideal position for the catheter tip during embolization is at the medial aspect of the horizontal segment of the UA, past the cervicovaginal branch

**Embolization**

- Embolization with 500-700 Tris-acryl gelatin microspheres (Merit Medical Inc.) or PVA particles
  - Use of smaller microspheres associated with an increased risk of minor adverse events
- Embosphere/contrast mixture is injected slowly under fluoroscopic guidance
- After achieving a good endpoint, the microcatheter should be pulled back to the origin of the UA and a manual injection run performed
- Bilateral uterine branches should be embolized to achieve optimal ischemia

Worthington-Kirch et al. Uterine Fibroid Embolization: Technical Aspects. Techniques in Vascular and Interventional Radiology, Vol 5, No 1 (March), 2002; pp 17-34

Example case:

**42 year-old female with menorrhagia and urinary frequency**











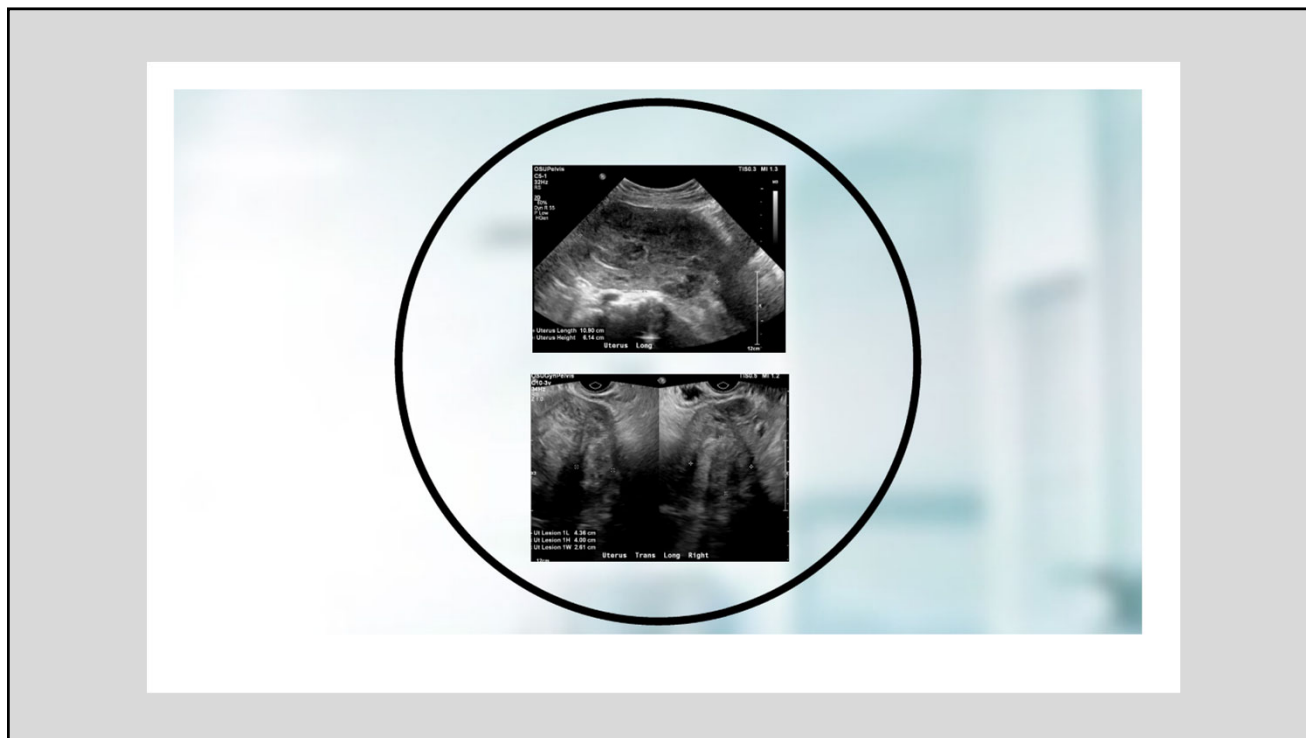

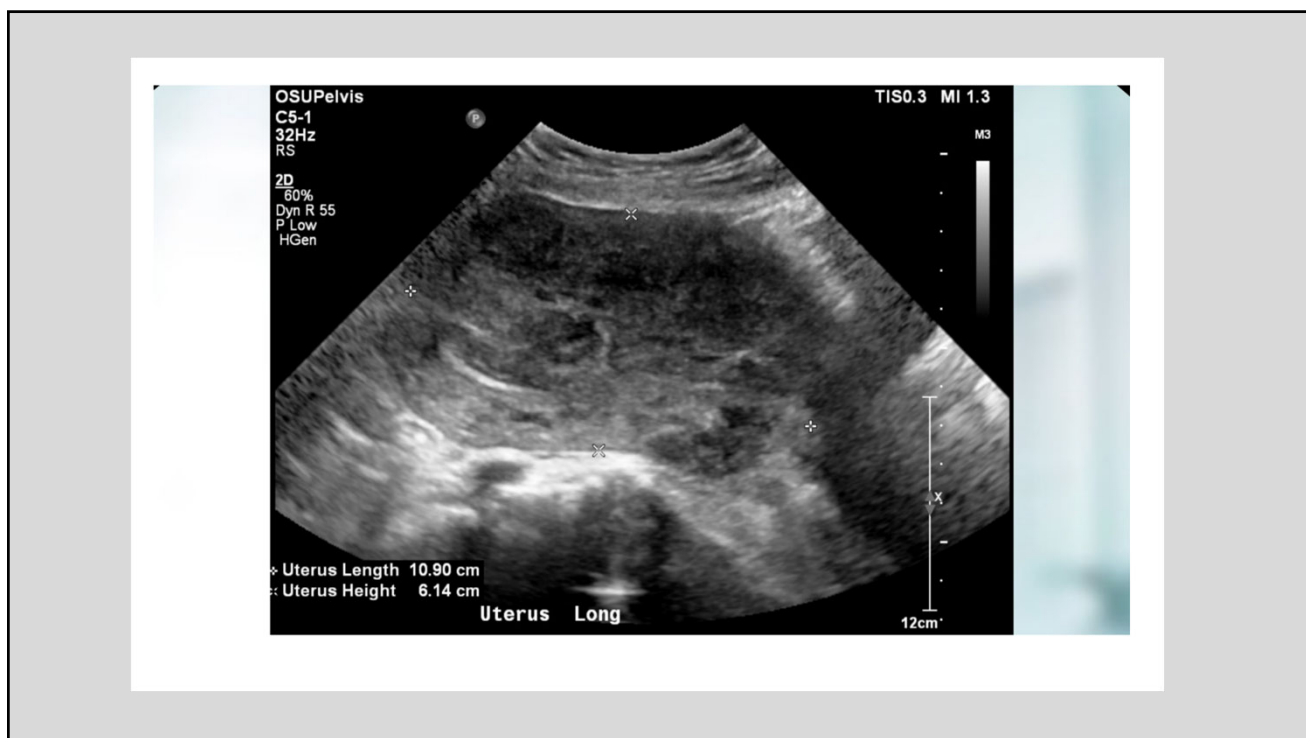

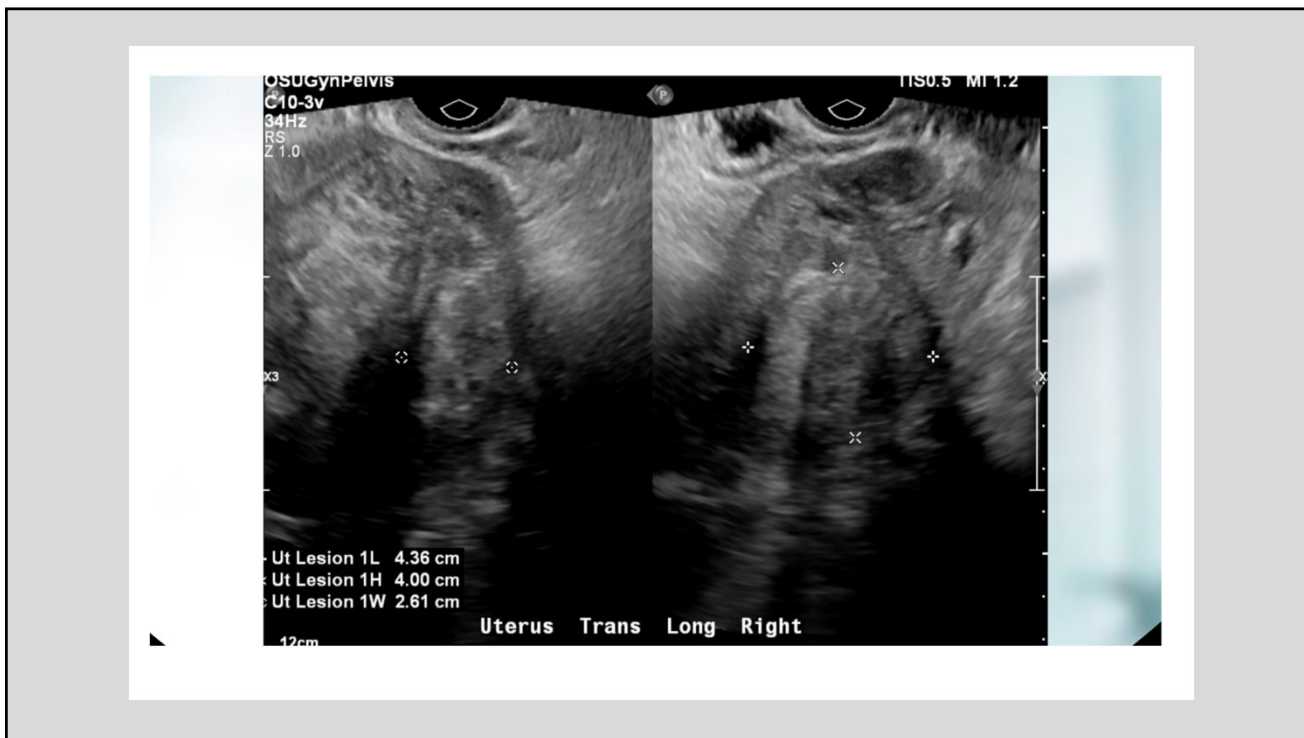

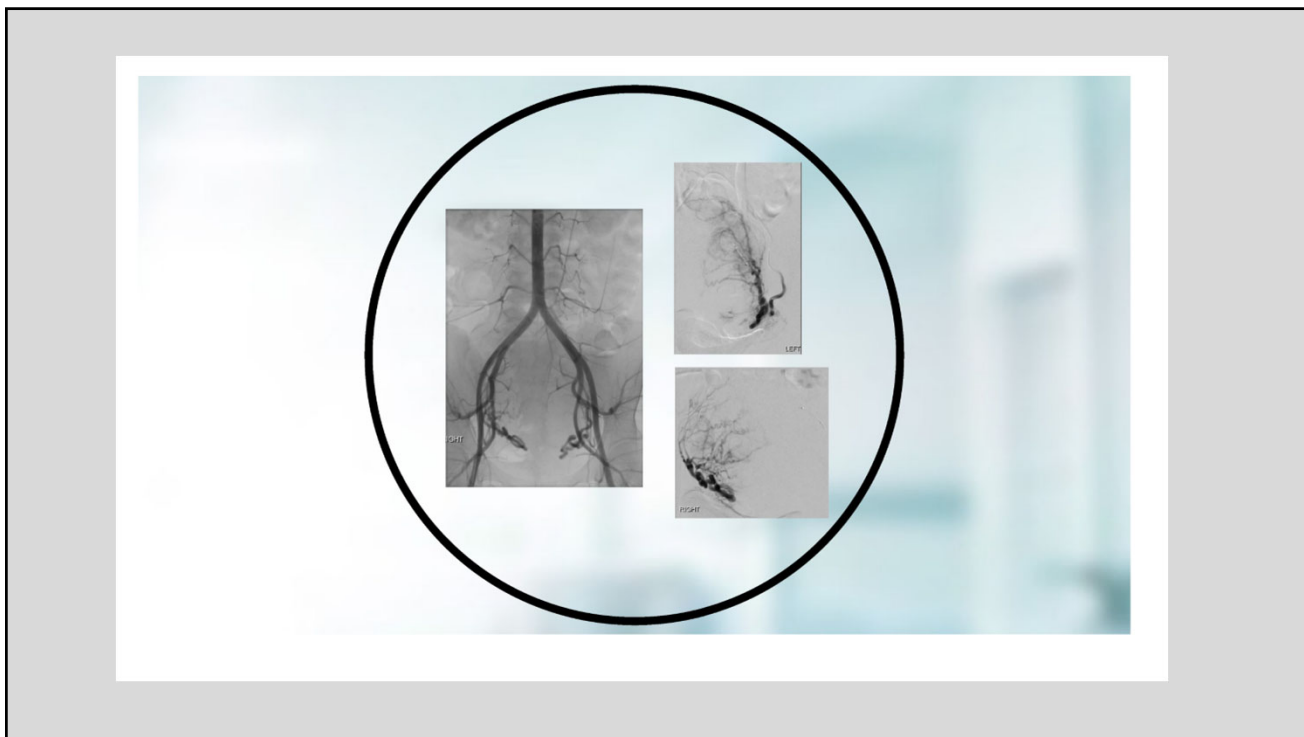

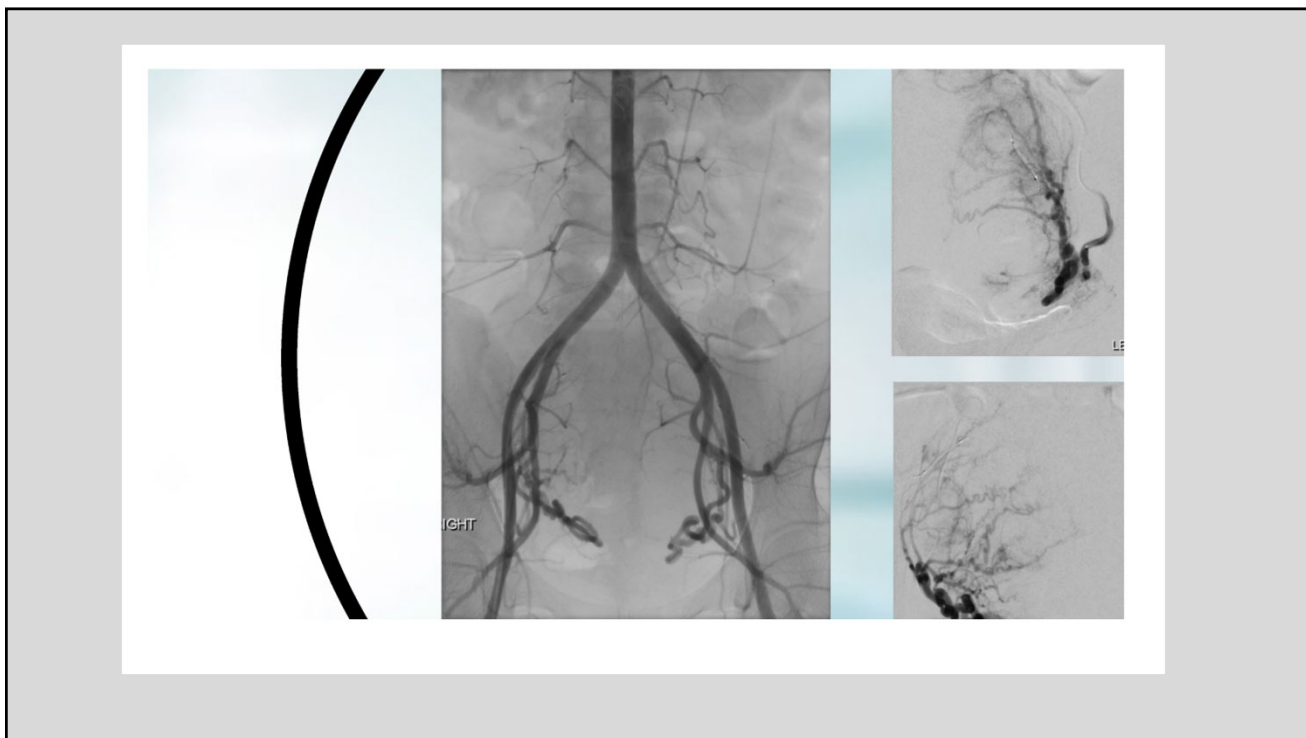

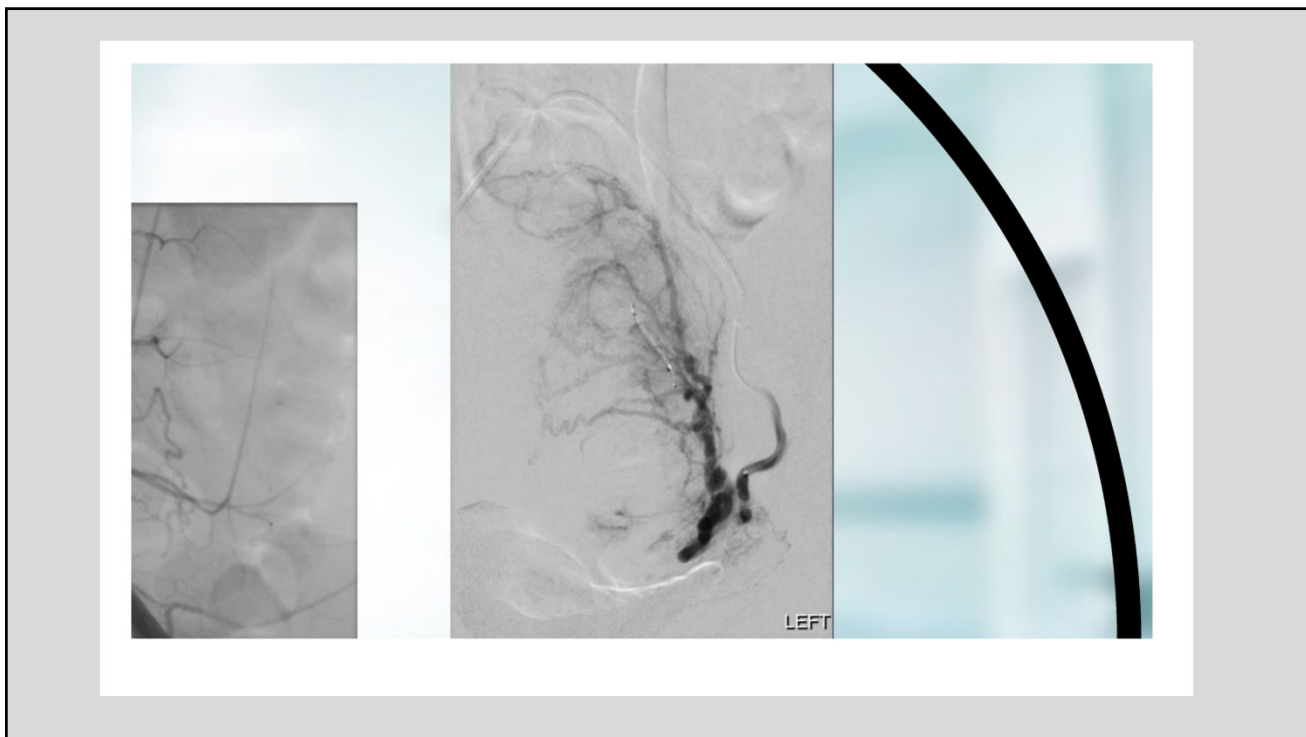

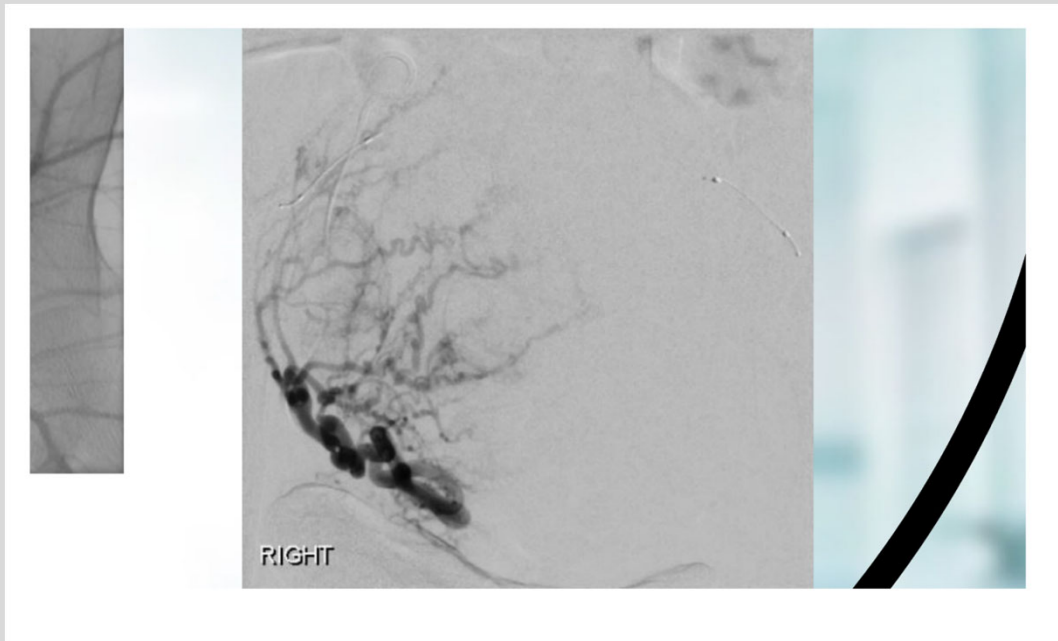

## Adjunctive Analgesia

- Initial postembolization pain usually peaks 6–8 hours after UAE and lasts up to 24 hours
- The initial pain peak is often managed with patient-controlled analgesia or epidural anesthesia, which necessitate hospital admission



# Adjunctive Analgesia

- Initial postembolization pain usually peaks 6–8 hours after UAE and lasts up to 24 hours
- The initial pain peak is often managed with patient-controlled analgesia or epidural anesthesia, which necessitate hospital admission

**Goals: Improve pain control after UAE and decrease re-admission rates**



## Superior Hypogastric Nerve Block

- The use of superior hypogastric nerve block (SHNB) has been well documented in the control of pelvic pain secondary to benign and malignant abnormalities
- Retrospective and prospective studies have documented superior hypogastric nerve block reduce the amount of pain-related narcotics and antiemetics after uterine artery embolization
- Performed pre-embolization, targeting superior hypogastric plexus under fluoroscopic guidance
  - **Inject:** Kenalog, Bupivacaine, +/- Clonidine




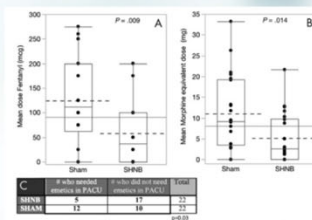

**Figure 3.** Positive effects of superior hypogastric nerve block (SHNB) on pain and nausea after uterine artery embolization. A, B. Box-and-whisker plots show mean dose of A, morphine (mg), B, morphine equivalent dose of narcotics used during stay in postanesthesia care unit (PACU) in SHNB and sham groups. Plots demonstrate individual participant means (M), group means (dashed line), maximum value (top whisker), 75% quartile (top of box), median (solid line in middle of box), 25% quartile (bottom of box), and lowest value (bottom whisker). C. Chart shows number of participants who needed antiemetics during their stay in PACU for both SHNB and sham groups.

Yoon et al. Superior Hypogastric Nerve Block as Post-Uterine Artery Embolization Analgesia: A Randomized and Double-Blind Clinical Trial. Radiology. Volume 299. Number 1-October 2018



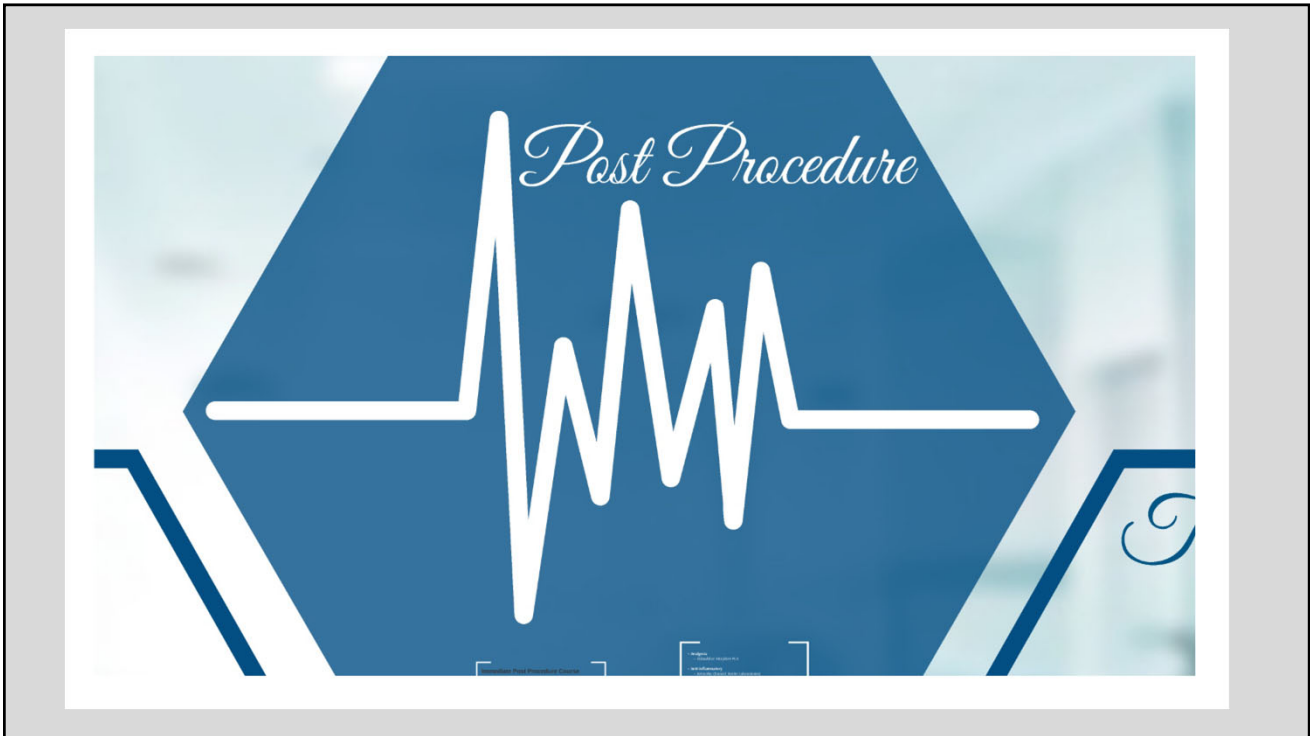

### Immediate Post Procedure Course

- Control the symptoms associated with the acute ischemia of the uterus: *abdominal cramps, nausea, and pain (Postembolization Syndrome)*
- Manifests in first 12 to 24 hours after the procedure, as tissue necrosis begins to release breakdown products
- Overnight admission recommended
- Monitor for vascular complications



- **Analgesia**
  - Dilaudid or Morphine PCA
- **Anti-inflammatory**
  - Ketorolac (Toradol, Roche Laboratories)
  - Analgesic action based on the inhibition of prostaglandin synthesis
- **Anti-Emetics**
  - Ondansetron
  - Promethazine
- **IV Fluid repletion**
- **At discharge:** Oral hydration, pain relievers, and nonsteroidal anti-inflammatory drugs, if needed
- **Follow-Up:** 1-week phone call with subsequent clinic visit at 3-months





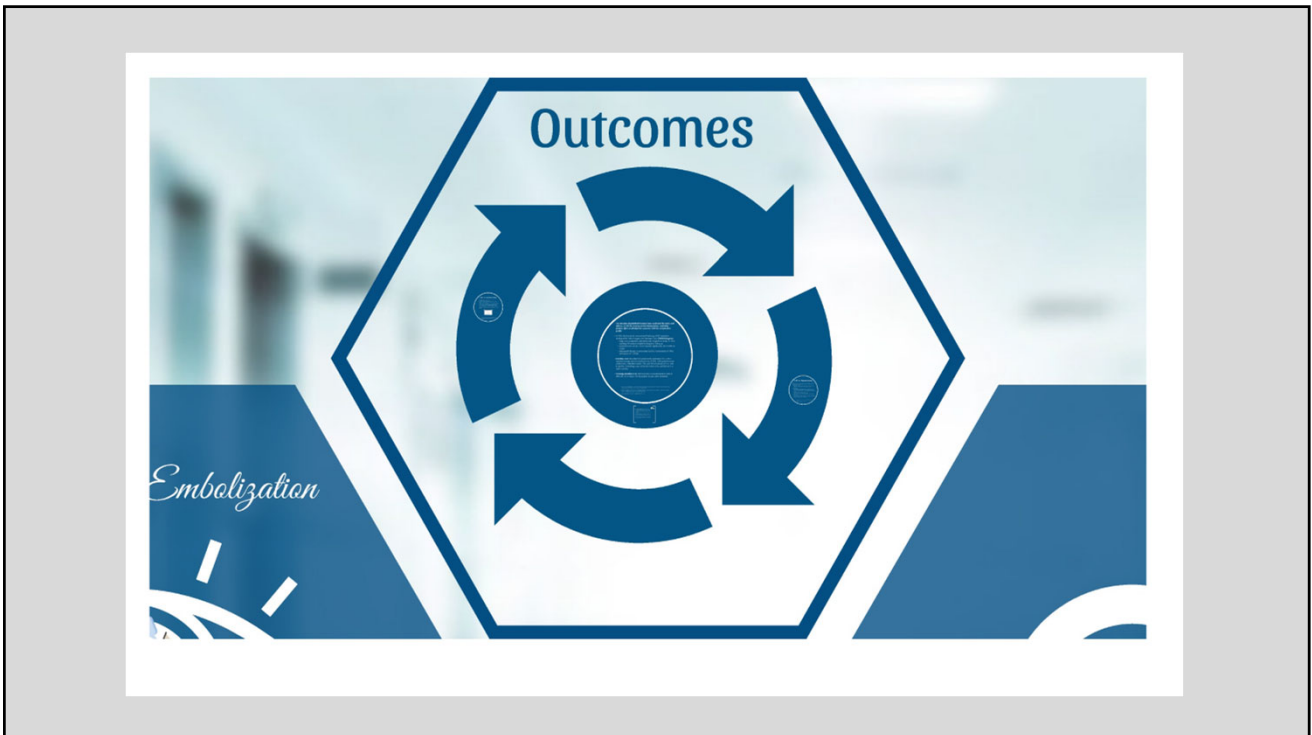

• Two decades of published literature have confirmed the safety and efficacy of UAE for treating uterine leiomyomata, confirming positive effect on all objective outcomes with low-complication profile

• In 1999, the Society of Interventional Radiology (SIR) Foundation developed the Fibroid Registry for Outcomes Data (**FIBROID Registry**)
 

- Single-arm, prospective, and multicenter longitudinal study, 72 sites enrolling 2112 patients eligible for long-term follow-up
- Symptom score and QoL score improved significantly at 6 months to 3 years
- Subsequent therapy: myomectomy (2.82%), hysterectomy (9.79%), and repeat UAE (1.83%)

• **Hutchins et al.** described 305 patients who underwent UAE, with a reported average reduction in uterine size of 48%. Bulk symptoms were satisfactorily controlled in 64%, 77%, and 92% of patients at 3, 6, and 12 months; menorrhagia was controlled in 86%, 85%, and 92% at 3, 6, and 12 months.

• **Scheurig-Muenkler et al.** demonstrated a sustained positive clinical effect of UAE in about 75% of patients 10 years after treatment.

Lippman et al., *Interventional Radiology* 2018; 23(1): 1-10. Safety and efficacy of uterine artery embolization as primary treatment for symptomatic leiomyomata. *J Vasc Med Biol* 2018; 30(1): 1-10.

Hutchins et al., *Journal of Vascular Medicine and Biology* 2010; 22(1): 1-10.

Scheurig-Muenkler et al., *Journal of Vascular Medicine and Biology* 2015; 27(1): 1-10.

## Effect on Fertility

• In 2010, **Homer and Saridogan** published a review of 277 completed pregnancies after UAE and compared reproductive outcomes to fibroid-containing pregnancies, finding that UAE resulted in a higher rate of miscarriage, delivery by cesarean section, and post-partum hemorrhage
 

- **Limitation:** heterogeneity in population demographics between the two groups

• **Pisco et al.** examined 74 patients seeking pregnancy following UAE, with 44 (59.5%) achieving pregnancy. Of the 39 (88.7%) who completed pregnancy at the time of the study, 33 (84.6%) had live births. In contrast to prior studies, the rates of pregnancy complications were lower overall.

• Review in 2014 encompassing 7 randomized controlled trials concluded that there was low-quality evidence to suggest improved fertility outcomes after myomectomy versus UAE

Homer H, Saridogan E. Uterine artery embolization for fibroids is associated with an increased risk of miscarriage. *Fertil Steril* 2010;96:524-50.

Pisco JM, Duarte M, Bilbao T, et al. Pregnancy after uterine fibroid embolization. *Fertil Steril* 2011;95:1121-5.

## Effect on Fertility



- In 2010, **Homer and Saridogan** published a review of 277 completed pregnancies after UAE and compared reproductive outcomes to fibroid-containing pregnancies, finding that UAE resulted in a higher rate of miscarriage, delivery by cesarean section, and post-partum hemorrhage
  - **Limitation:** heterogeneity in population demographics between the two groups
- **Pisco et al.** examined 74 patients seeking pregnancy following UAE, with 44 (59.5%) achieving pregnancy. Of the 39 (88.7%) who completed pregnancy at the time of the study, 33 (84.6%) had live births. In contrast to prior studies, the rates of pregnancy complications were lower overall.
- Review in 2014 encompassing 7 randomized controlled trials concluded that there was low-quality evidence to suggest improved fertility outcomes after myomectomy versus UAE

**SIR no longer considers the desire to maintain childbearing potential as a relative contraindication to UAE**

Homer U, Saridogan E. Uterine artery embolization for fibroids is associated with an increased risk of miscarriage. *Fertil Steril* 2010;94:1240-3.  
Pisco JM, Duarte M, Bilbao T, et al. Pregnancy after uterine fibroid embolization. *Fertil Steril* 2011;95:1121-6.e6.

## UAE vs. Hysterectomy

- The **EMMY trial** was a large, multicenter, randomized trial comparing UAE with hysterectomy
- Recovery time was faster in the UAE group, and no significant difference in complication rate.
- Symptom control and improvement in health-related quality of life were equal at 1, 2, 5, and 10 years following the procedures.
- At the 2-year follow-up, 24% of patients who had undergone successful UAE went on to receive hysterectomy for persistent symptoms; 31% of patients received hysterectomy at the 10-year follow-up.



Heddenkamp WL, Wilkers NA, Birnie E, et al. Symptomatic uterine fibroids: treatment with uterine artery embolization or hysterectomy: results from the randomized clinical trial: embolization versus hysterectomy (EMMY) trial. *Radiology* 2018; 288:1824-32.

**FIGURE 3**  
**Graphs show health related quality of life scores through 10 years of follow-up**



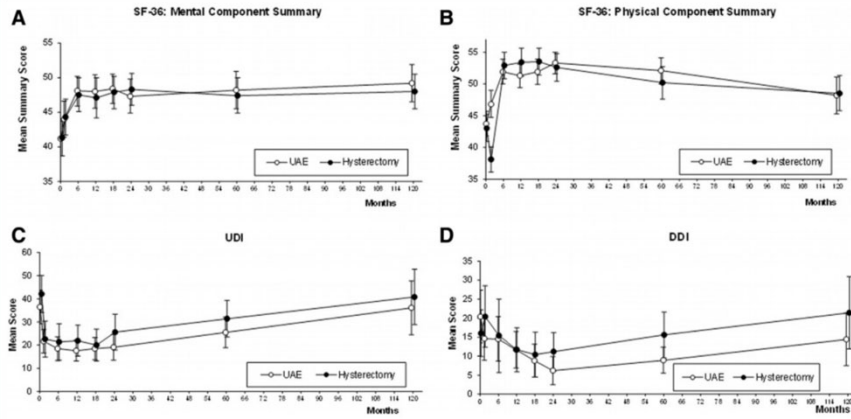

For Short Form (SF)-36 mental and physical component summaries, higher scores indicate better functioning; for urogenital distress inventory (UDI) and defecation distress inventory (DDI), higher scores indicate worse functioning.

UAE, uterine artery embolization.

de Bruijn et al. Embolization vs hysterectomy in uterine fibroid treatment: 10-year outcome. *Am J Obstet Gynecol* 2016.

### UAE vs. Hysterectomy

- The **EMMY trial** was a large, multicenter, randomized trial comparing UAE with hysterectomy
- Recovery time was faster in the UAE group, and no significant difference in complication rate.
- Symptom control and improvement in health-related quality of life were equal at 1, 2, 5, and 10 years following the procedures.
- At the 2-year follow-up, 24% of patients who had undergone successful UAE went on to receive hysterectomy for persistent symptoms; 31% of patients received hysterectomy at the 10-year follow-up.



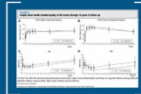

Jha HK, Wang WJ, Wilkins NA, Biner E, et al. Symptomatic uterine fibroids: treatment with uterine artery embolization or hysterectomy—results from the randomized clinical trial Embolization versus hysterectomy (EMMY) trial. *Radiotherapy*. 2016; 16(2): 123-32.

## UAE vs. Myomectomy

- **Narayan et al** demonstrated no statistically significant difference in the number of patients requiring repeat interventions after abdominal myomectomy (14%) versus UAE (8%;  $p = 0.204$ )
- Higher symptom severity score improvements were seen in patients treated with UAE versus abdominal myomectomy (34 vs 31;  $p = 0.02$ )
- **The FEMME Trial**
  - Uterine Fibroid System-QOL questionnaire at 2 years was  $84.6 \pm 21.5$  in the myomectomy group and  $80.0 \pm 22.0$  in the uterine-artery embolization group, though both procedures resulted in substantial improvement as compared with baseline
  - Menstrual bleeding scores similar in the two groups
  - Overall incidence of complications associated with both procedures was low and comparable
  - Median length of hospital stay was 2 days for UAE vs. 4 days for myomectomy
  - Additional procedures were performed in 7% of the women in the myomectomy group, as compared with 16% in the UAE group

Mauryonda et al. Uterine Artery Embolization or Myomectomy for Uterine Fibroids N Engl J Med 2020;383:440-51.  
 Narayan et al. J Vasc Interv Radol 2010; 21:1011-1017

## Take Home Message

Procedure

- Current body of published literature about UAE demonstrates the safety and efficacy of this procedure for the treatment of symptomatic leiomyomata
- In patients who do not wish to pursue surgical options, UAE is well-established as a safe and viable alternative with comparable symptom control and improvement in health-related quality of life
- While the vast majority of patients achieve symptom relief, it is important to counsel patients about possibility for further surgical intervention

### *Where do we go from here?*

- More multidisciplinary collaboration
- Dispersion of more information on UAE to patients & clinicians
- Further large, prospective studies investigating UAE versus surgical interventions
- Techniques to augment more traditional UAE such as hypogastric nerve block and radial artery access may improve patients' experience and recovery time.